

OPEN MEMBRANE ALVEOLAR RIDGE PRESERVATION OF A SEVERELY COMPROMISED EXTRACTION SOCKET WITH LAMINAR BONE AND AMNION- CHORION MEMBRANE

Academy of Osseointegration 2026

Kelly Cusack DMD – Dr. Sivaraman Prakasam BDS,
MSD, PhD.



College of Dentistry
and Dental Clinics

Introduction – Materials - Surgery

Guided Bone Regeneration #9 – Laminar Bone Allograft, DFDBA, Amnion-Chorion Membrane

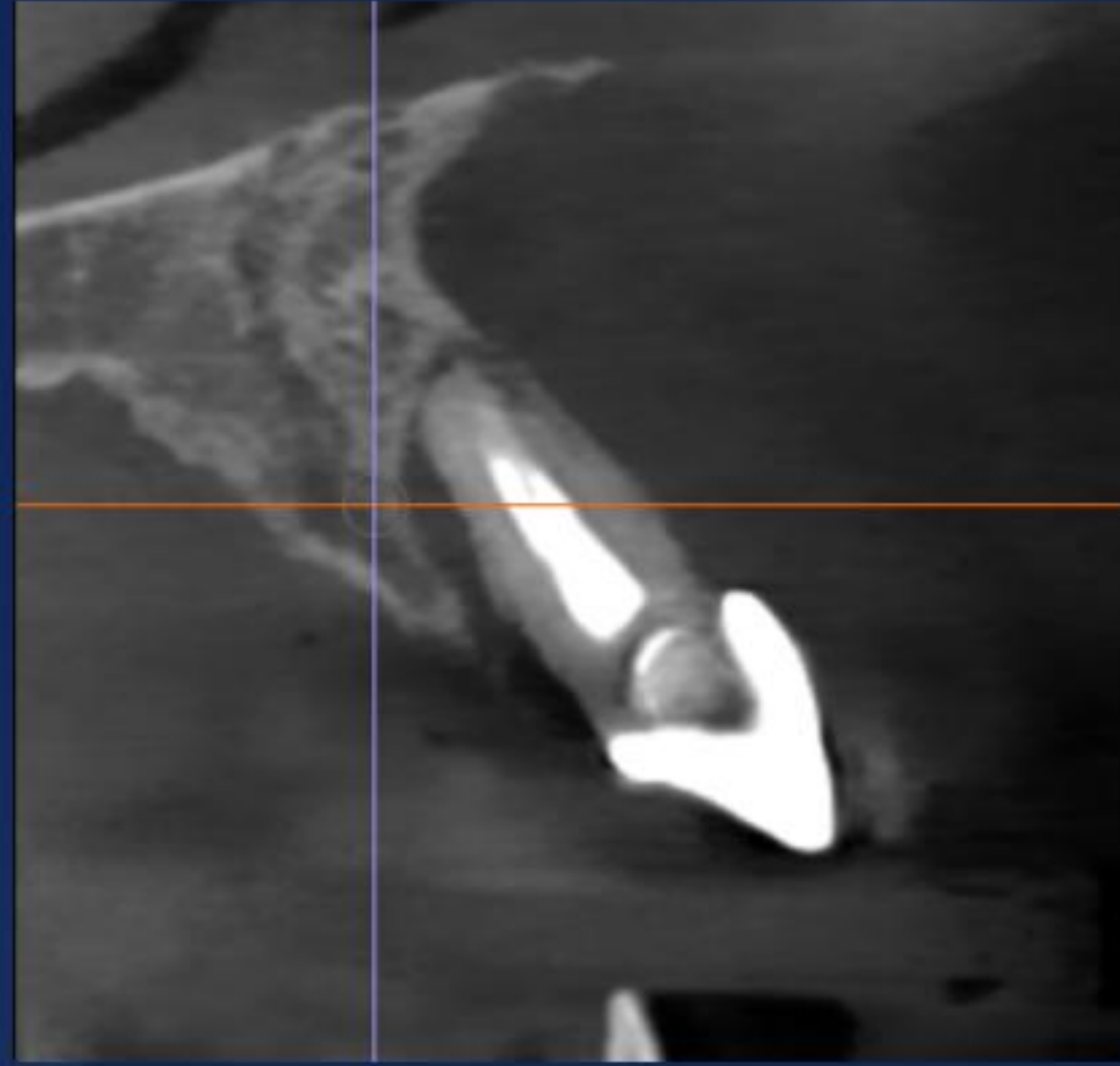

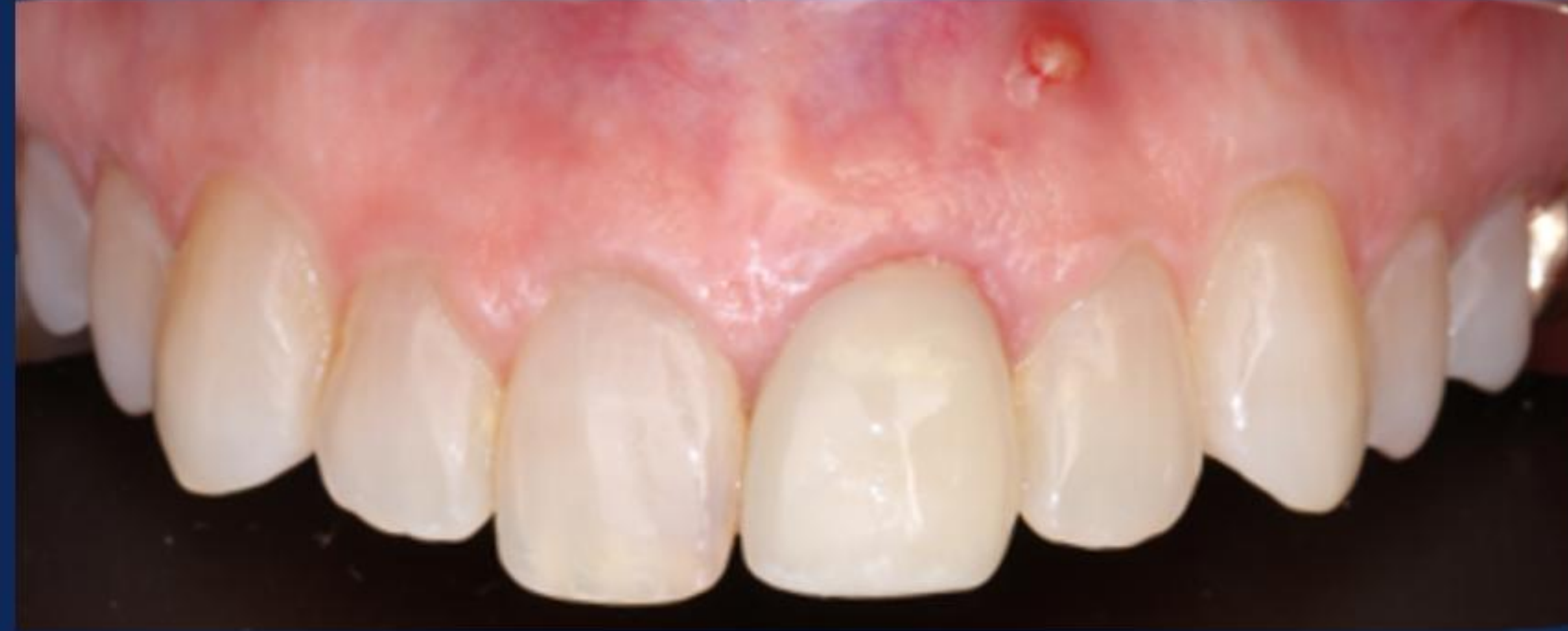

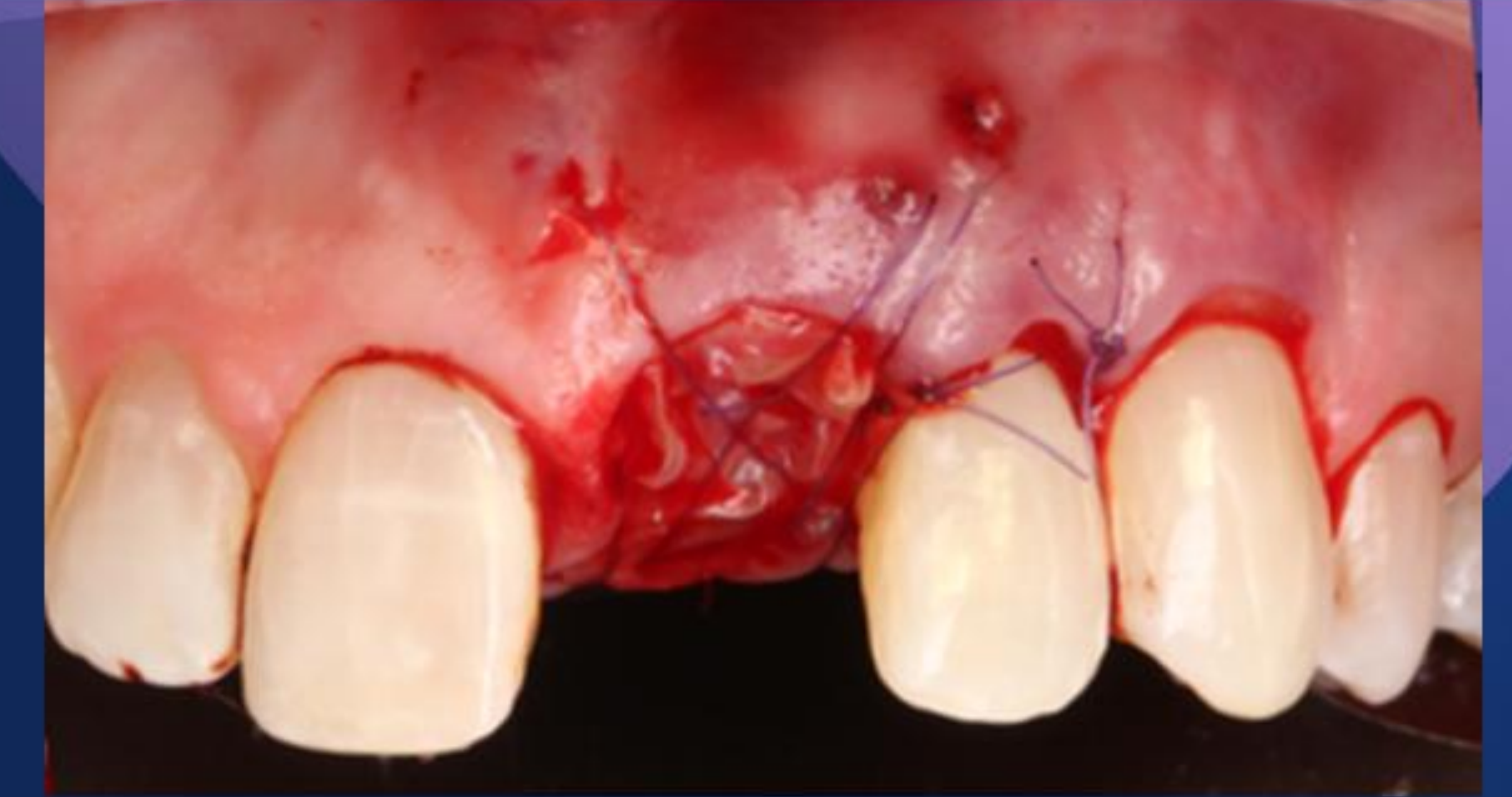

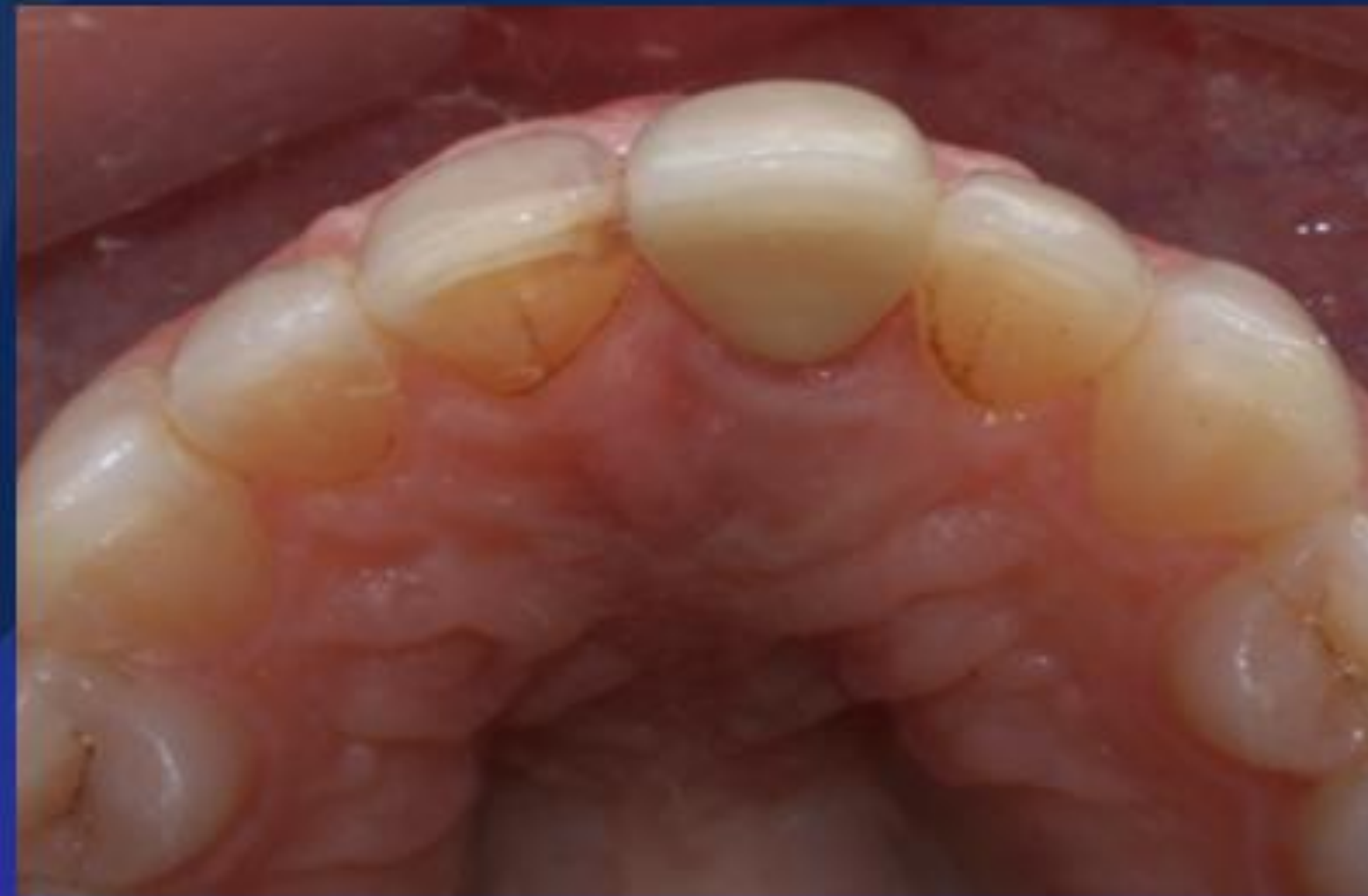

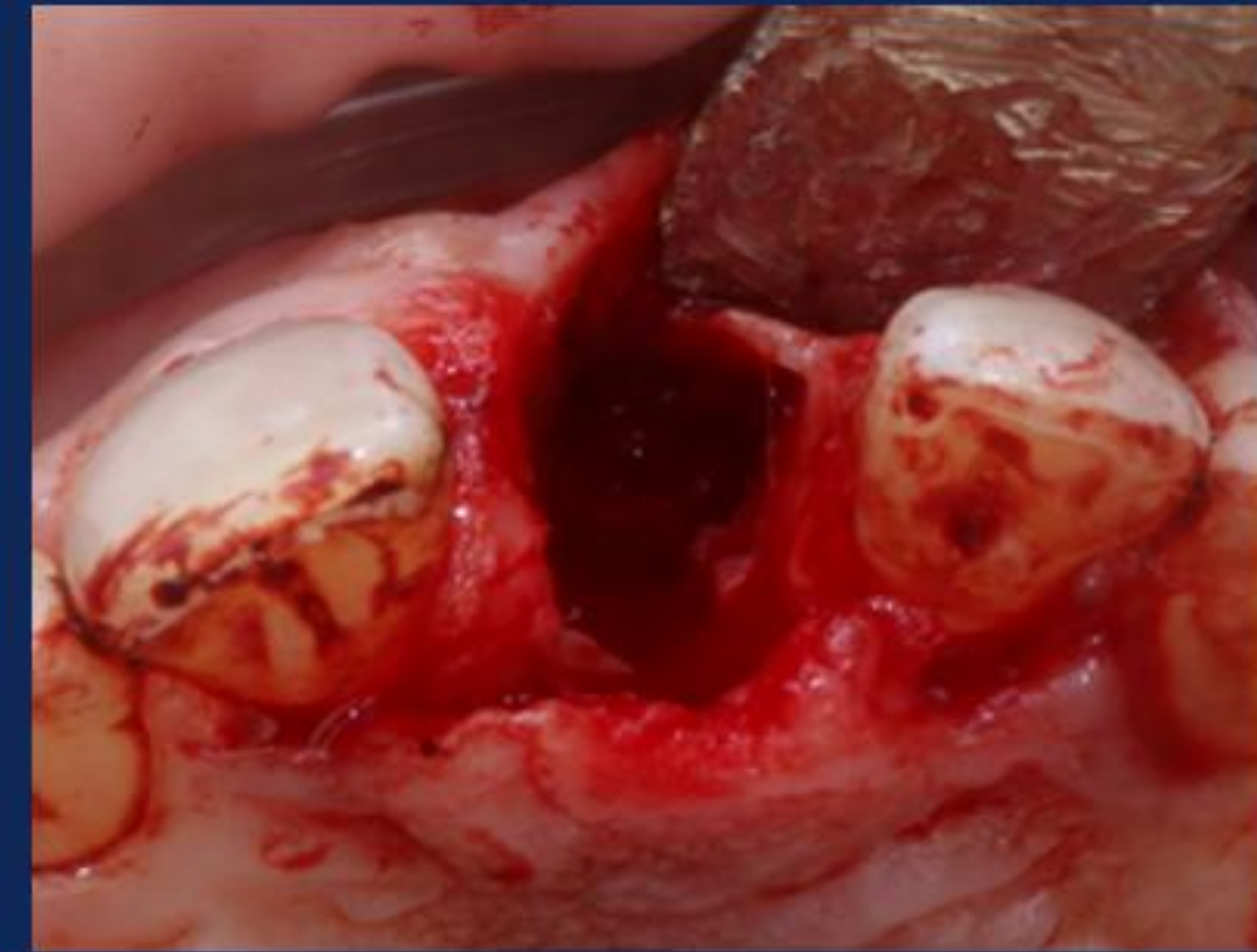

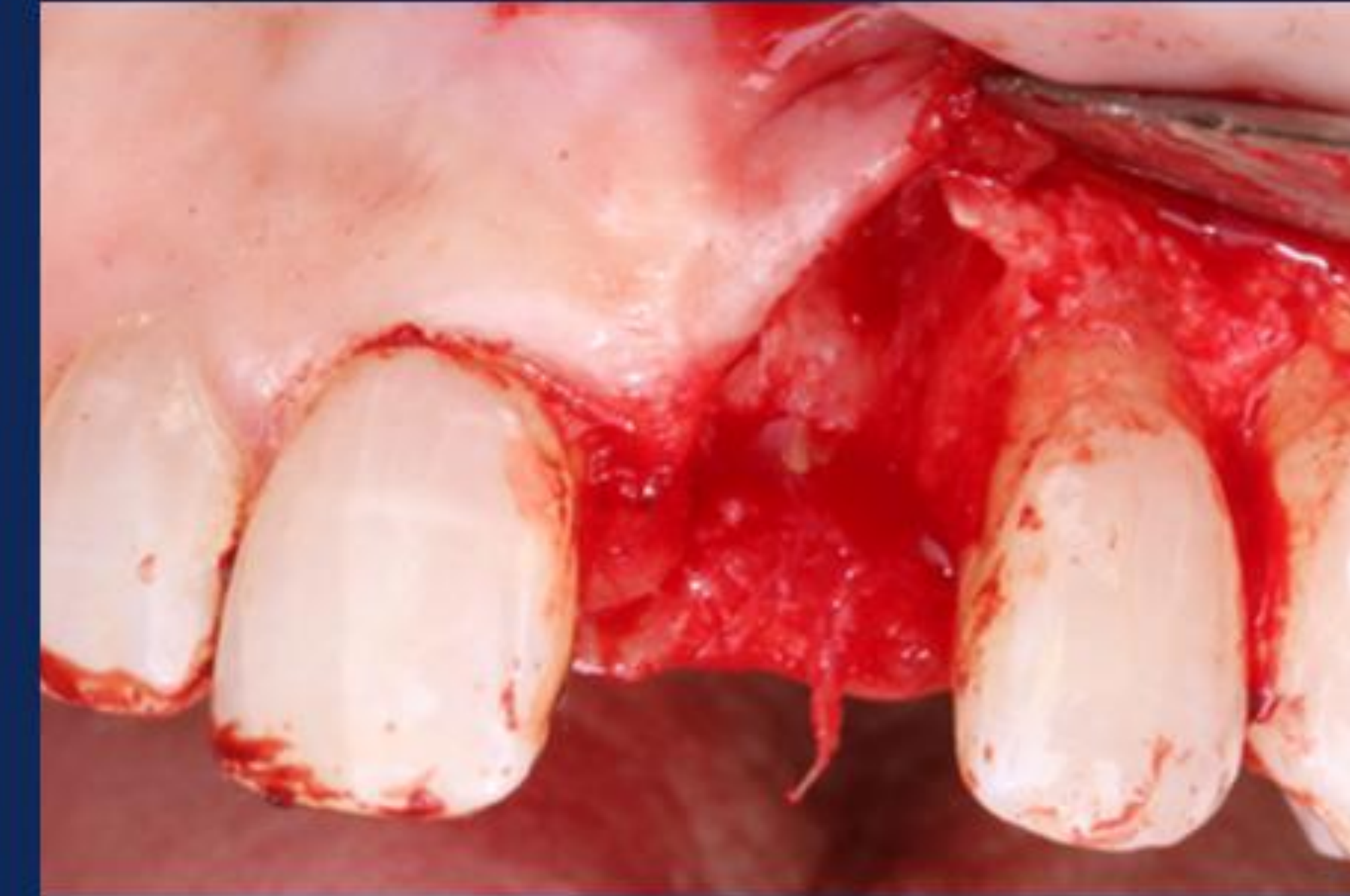

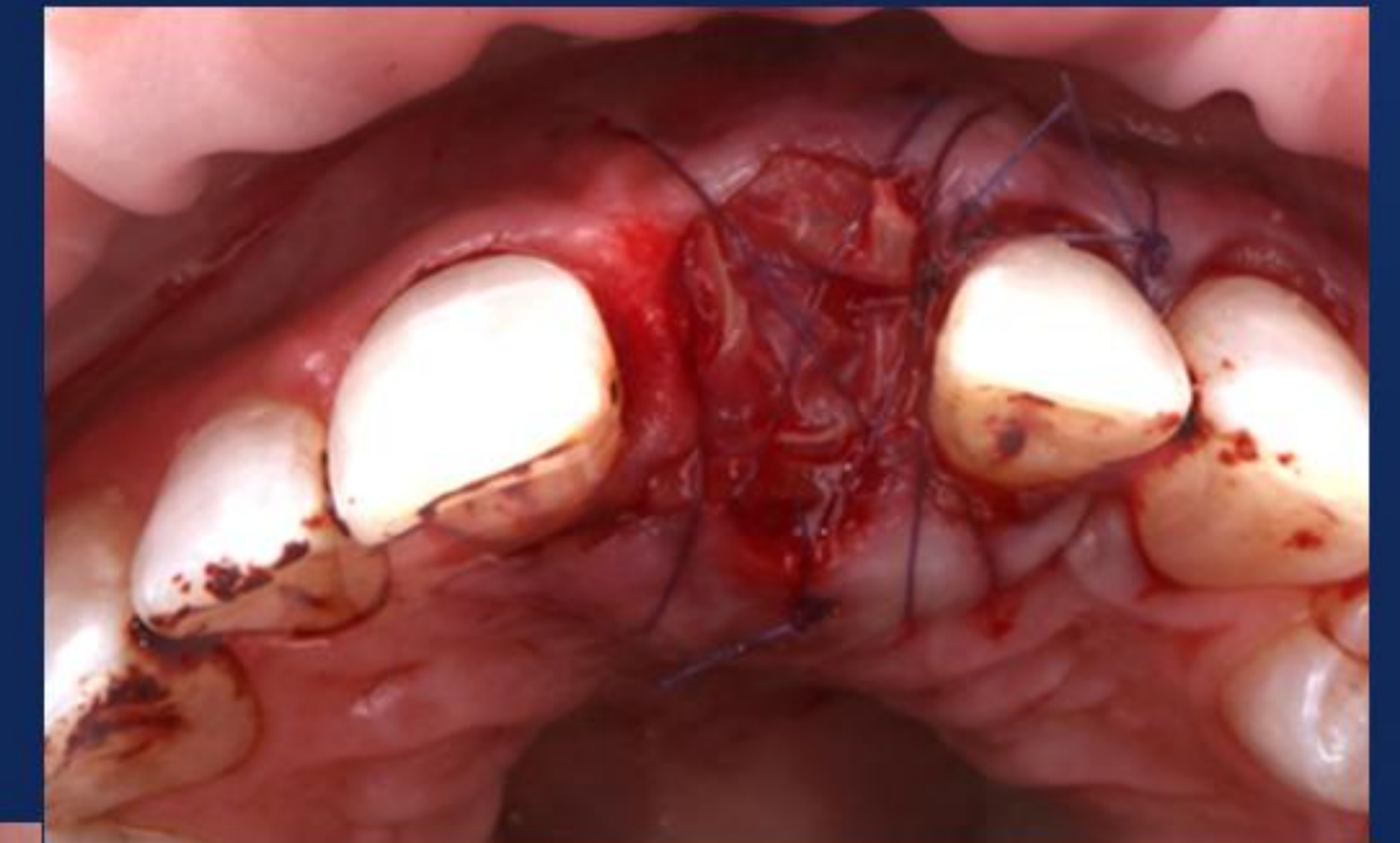

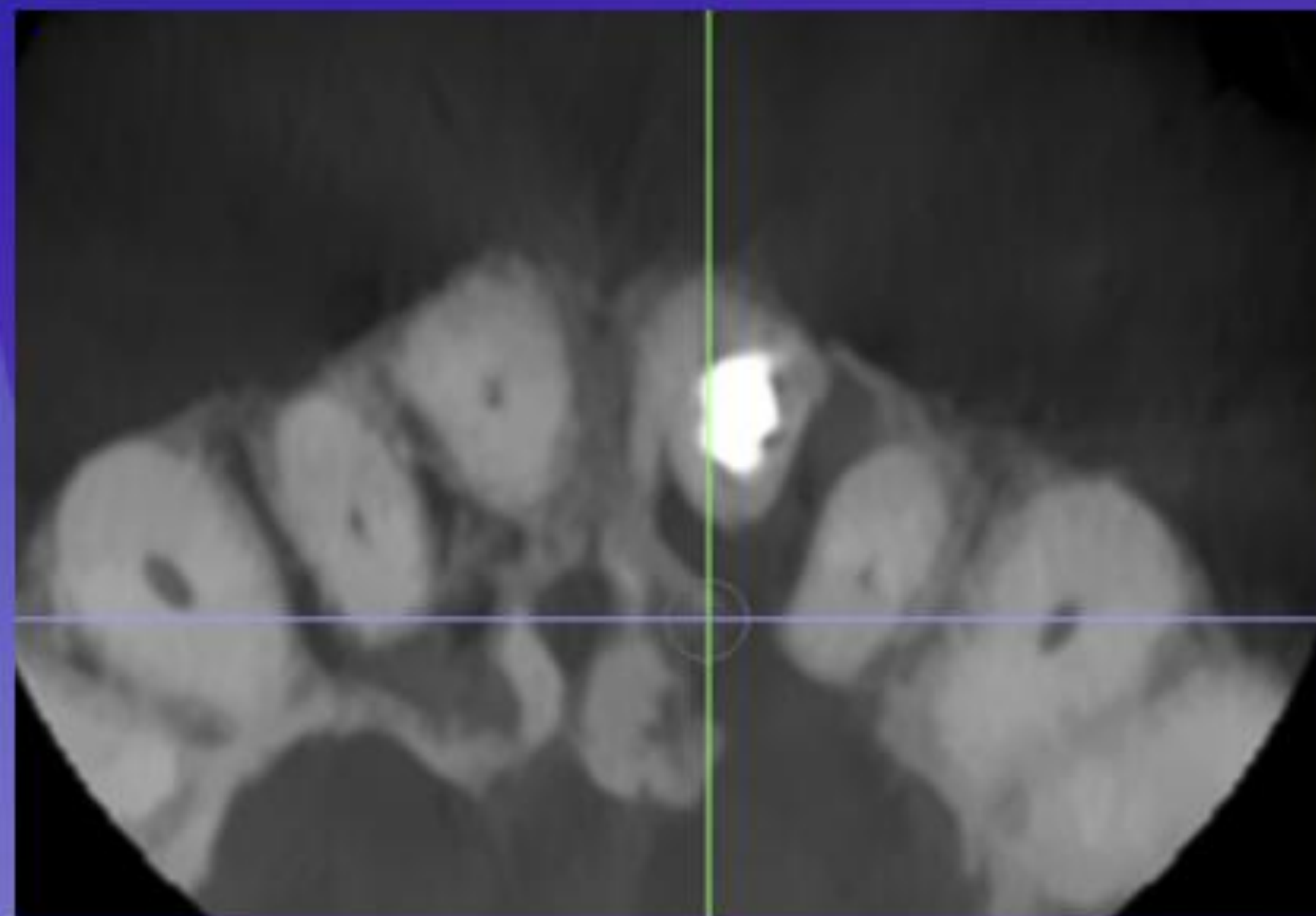

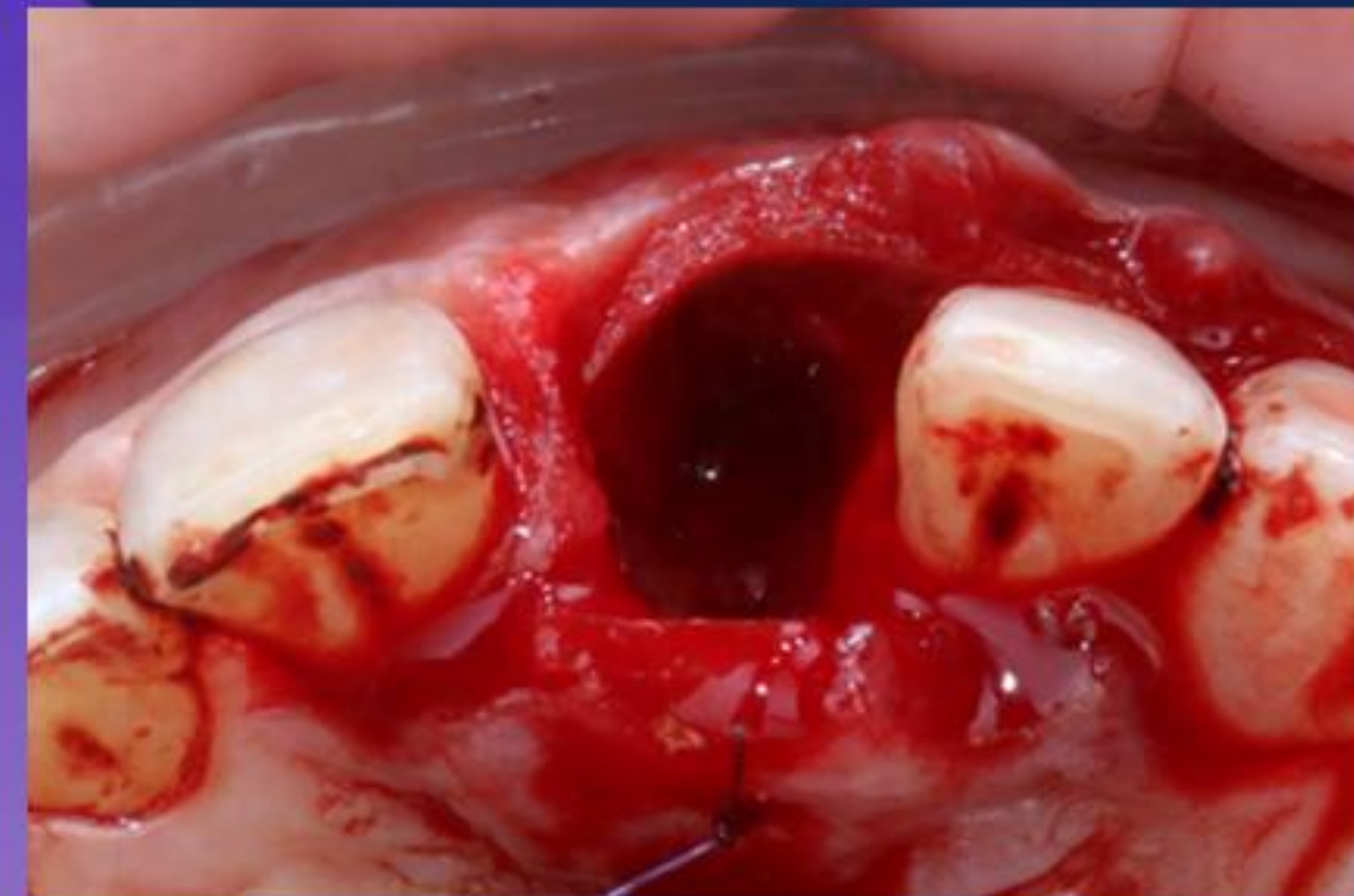

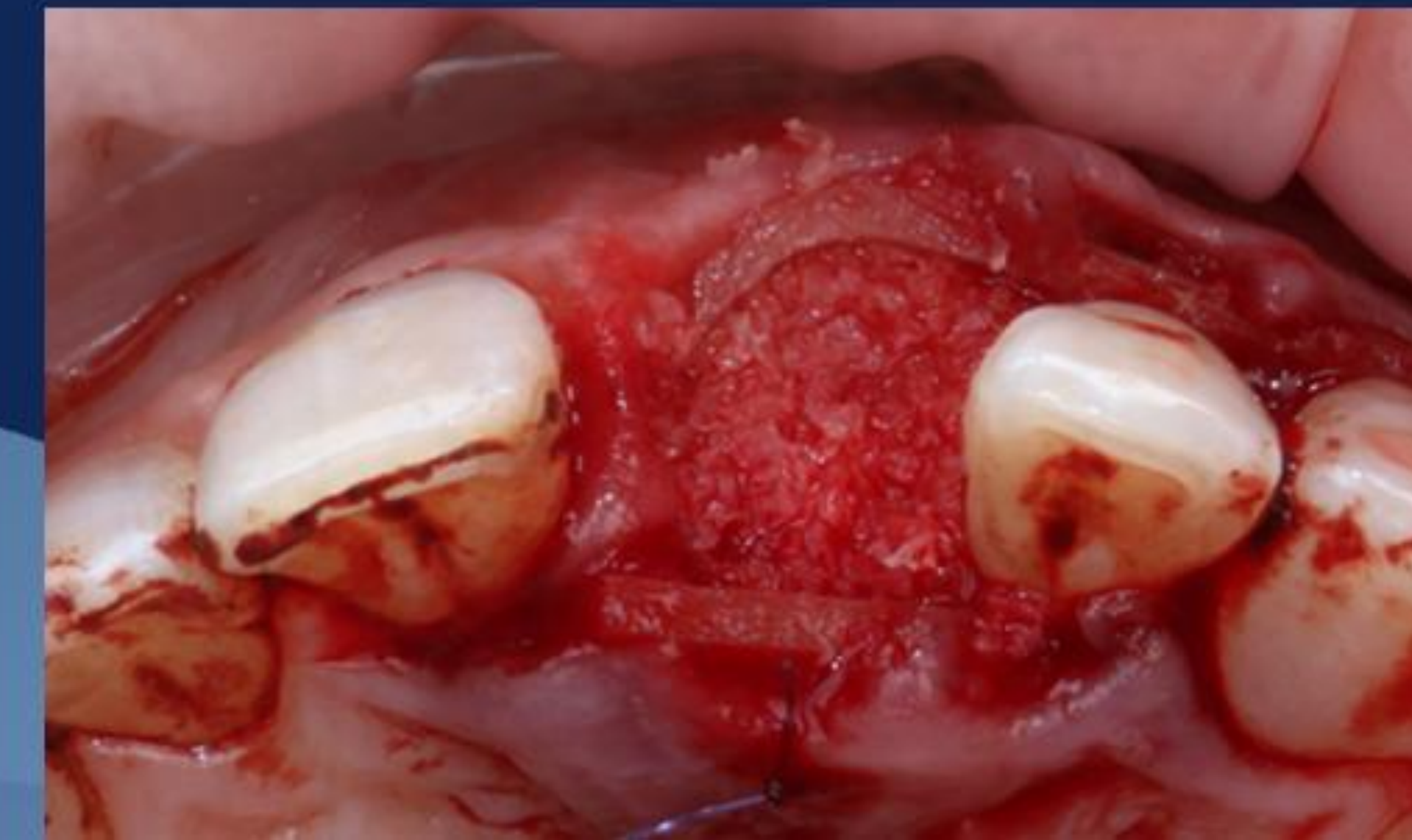

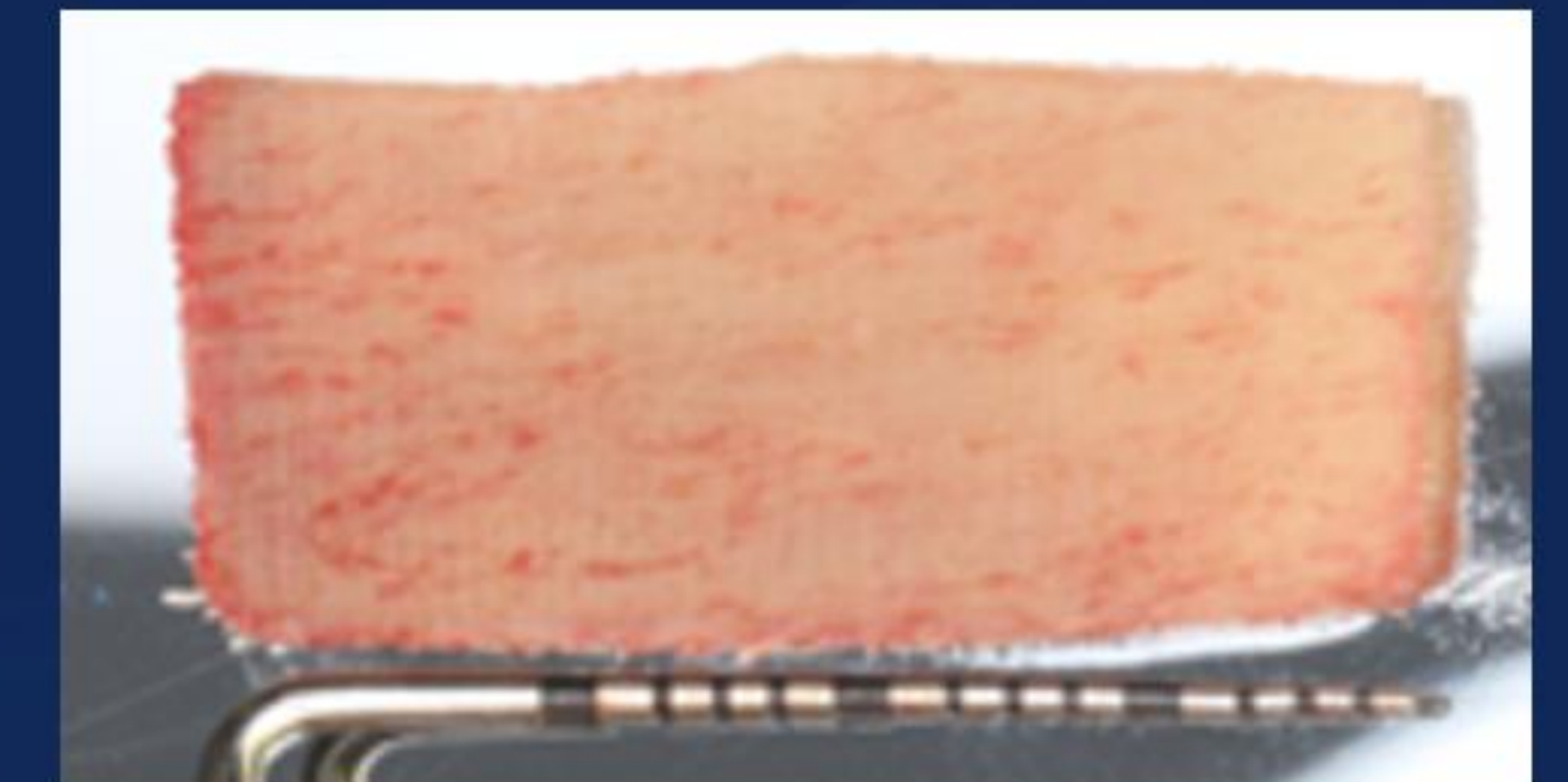

2 Week Post-Op



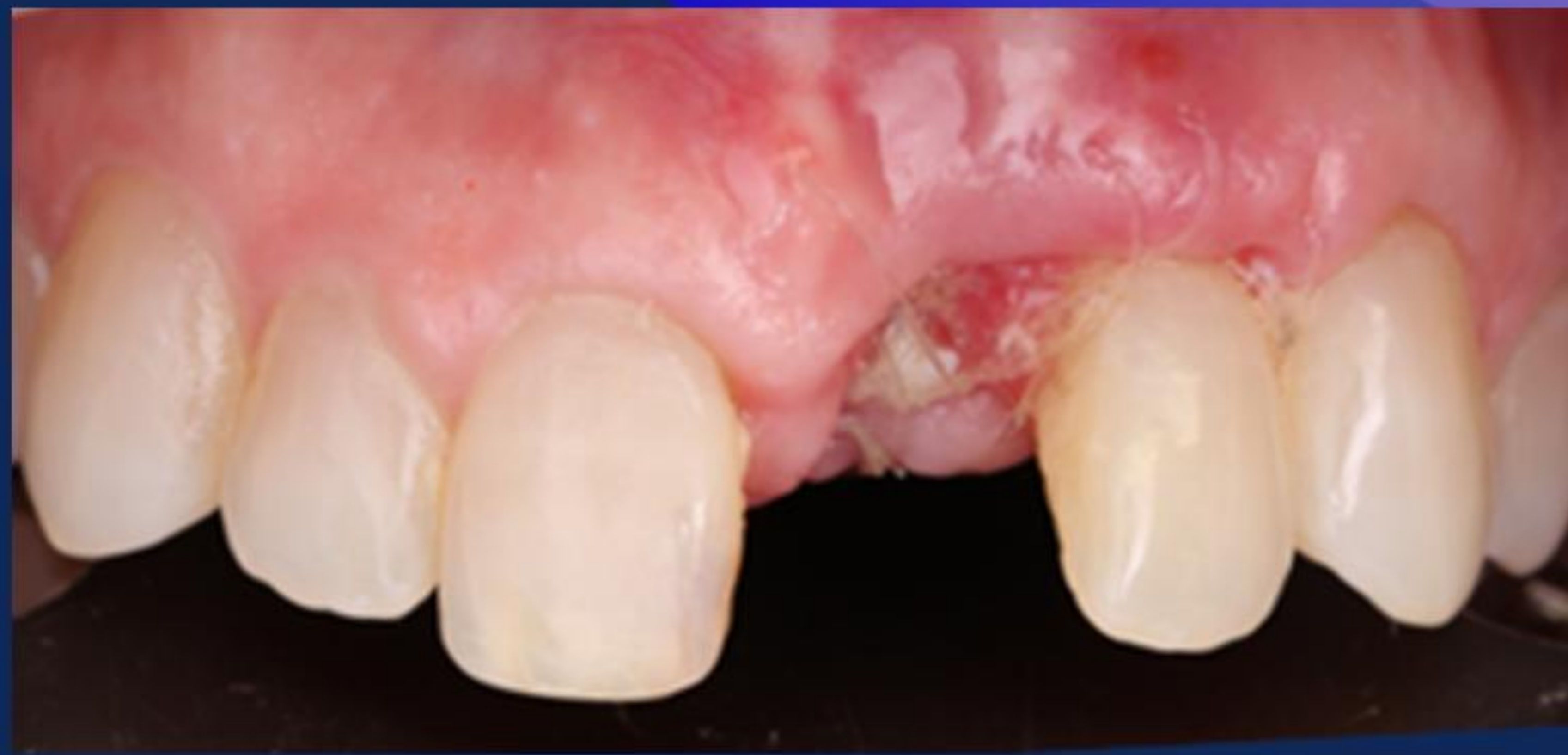

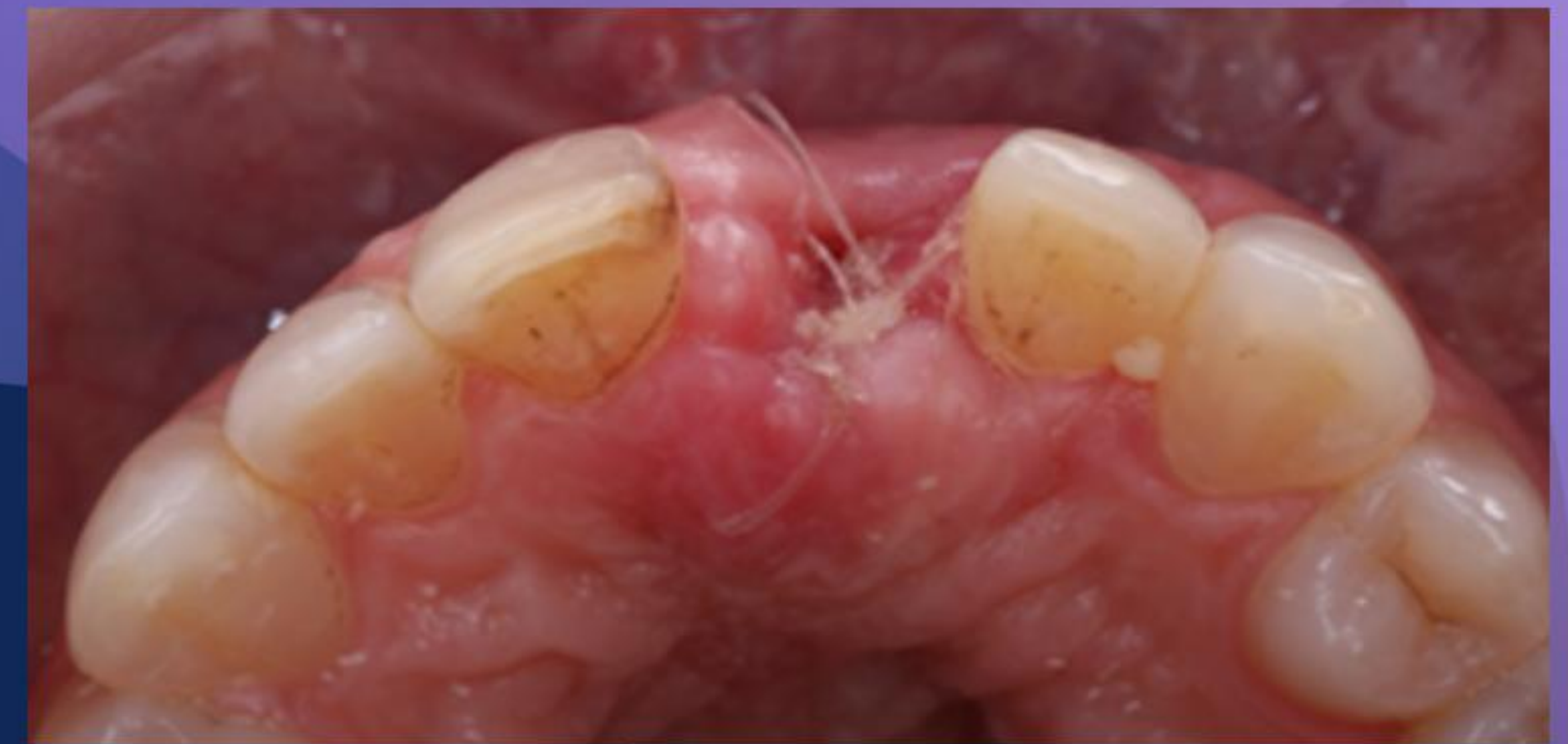

3 Month Post-OP





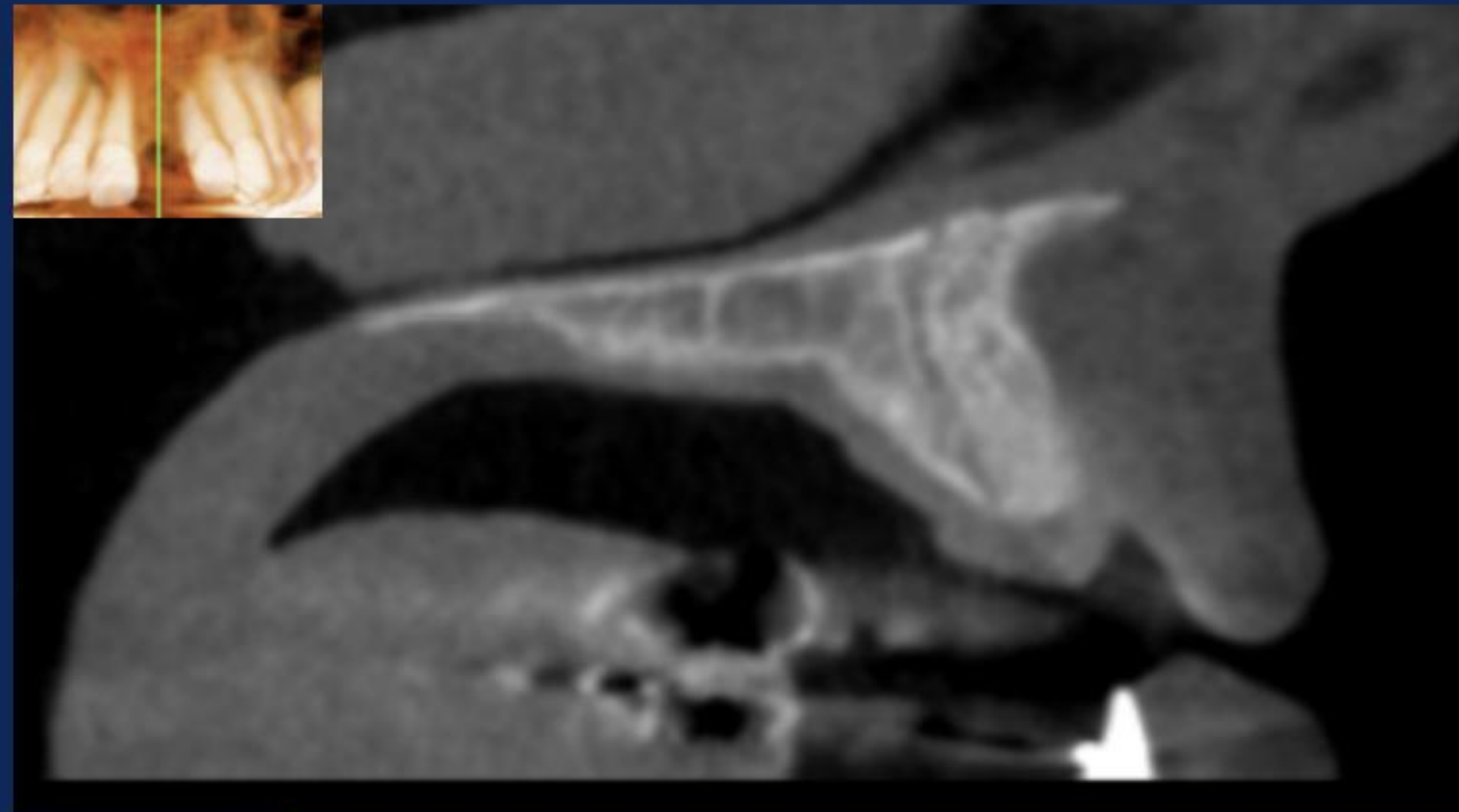

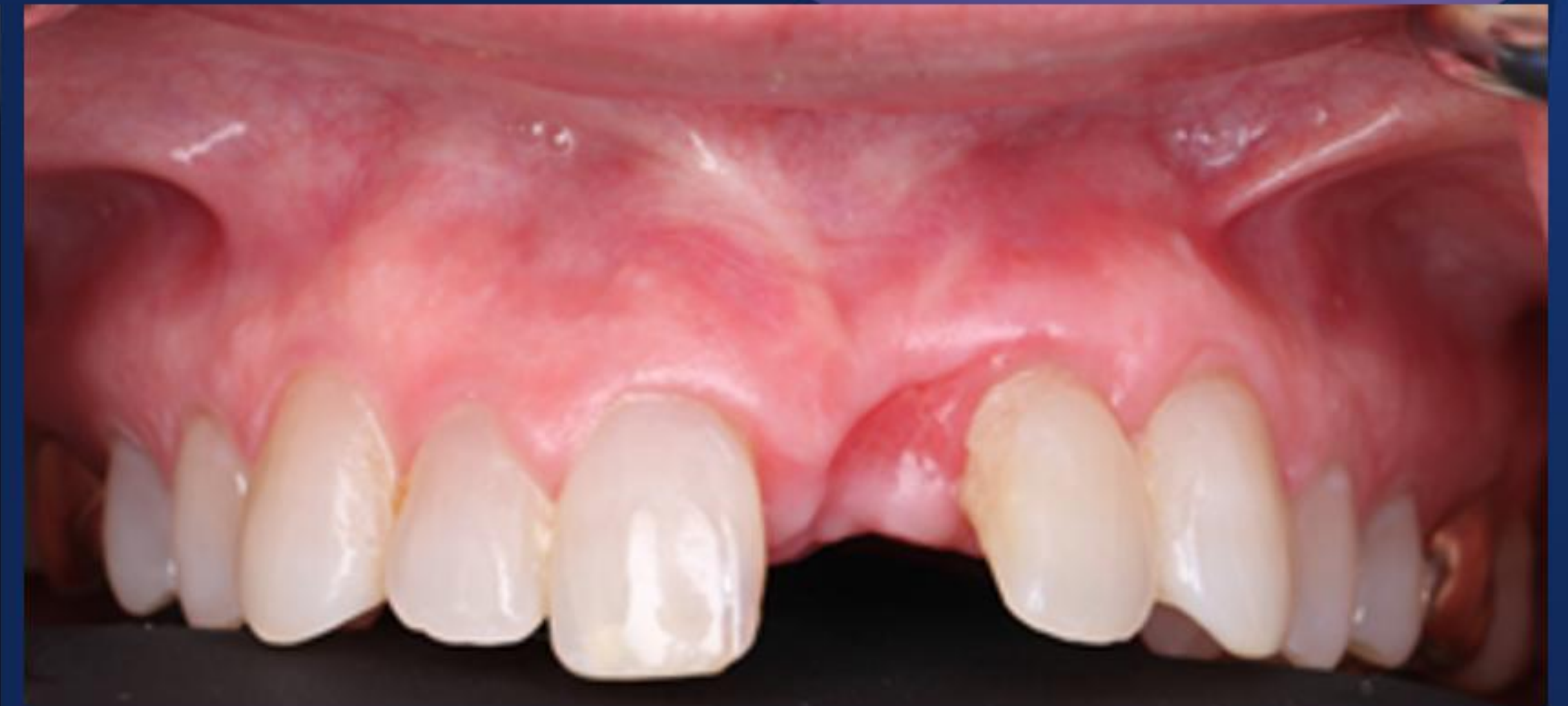

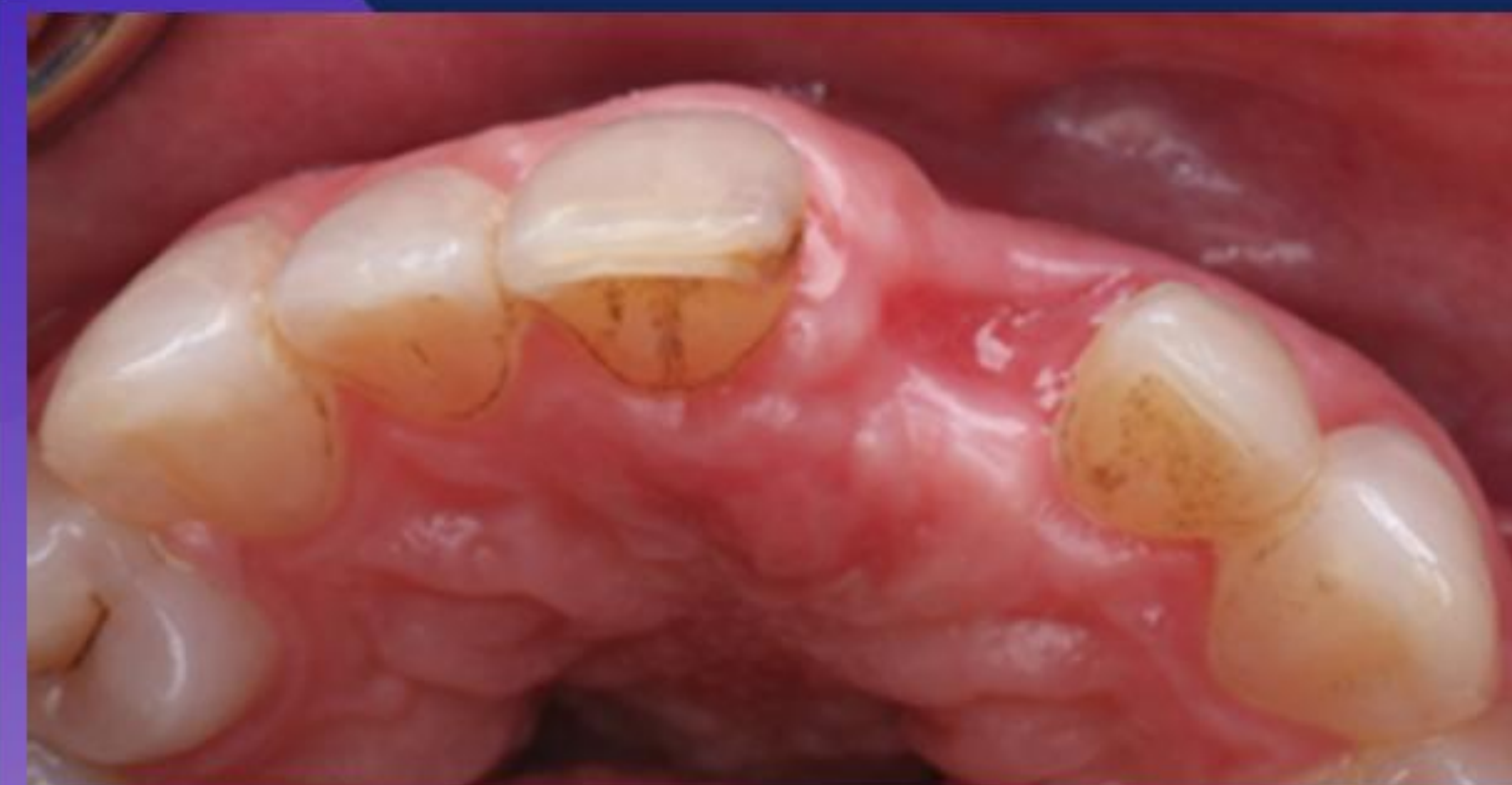

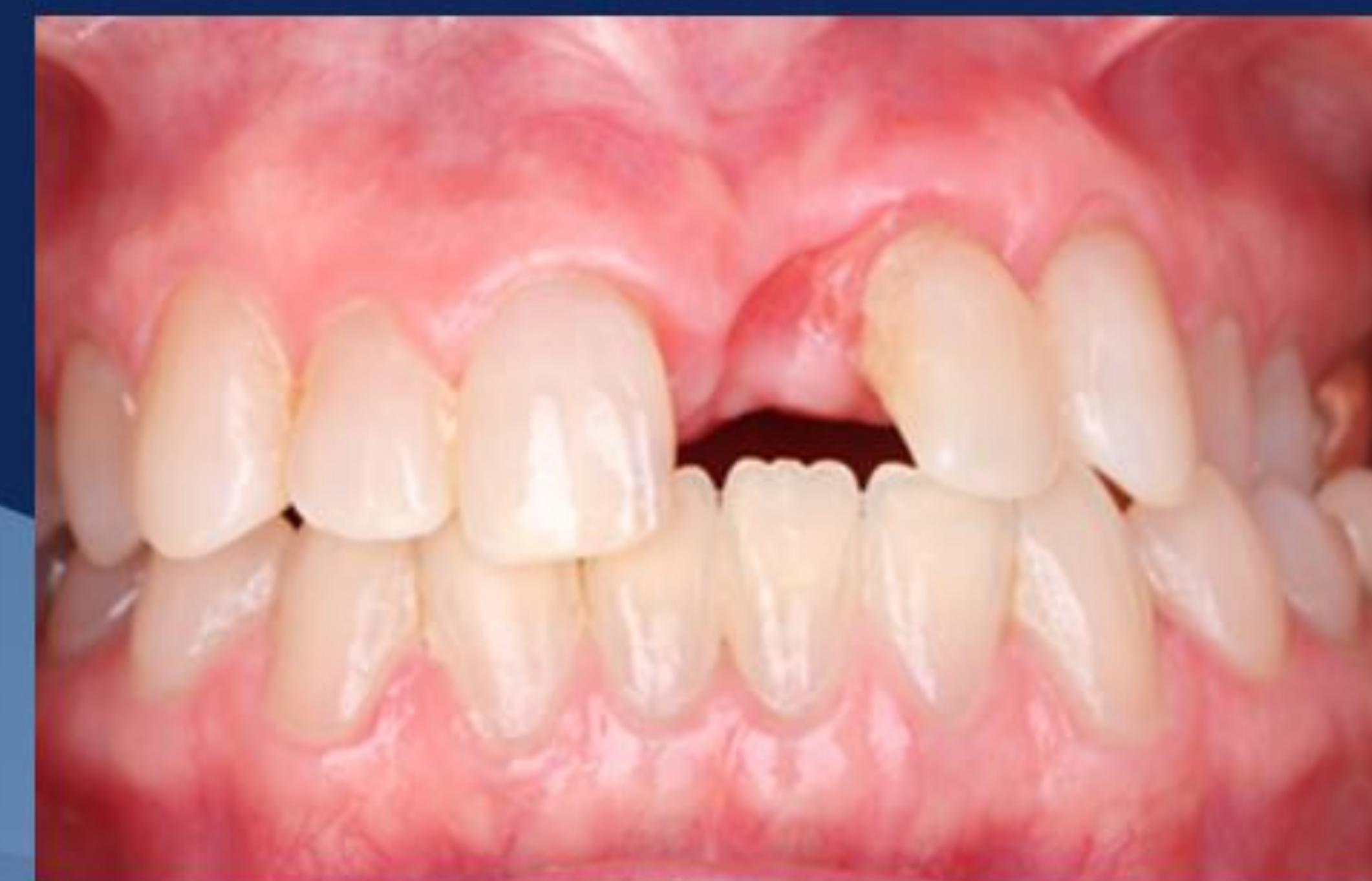

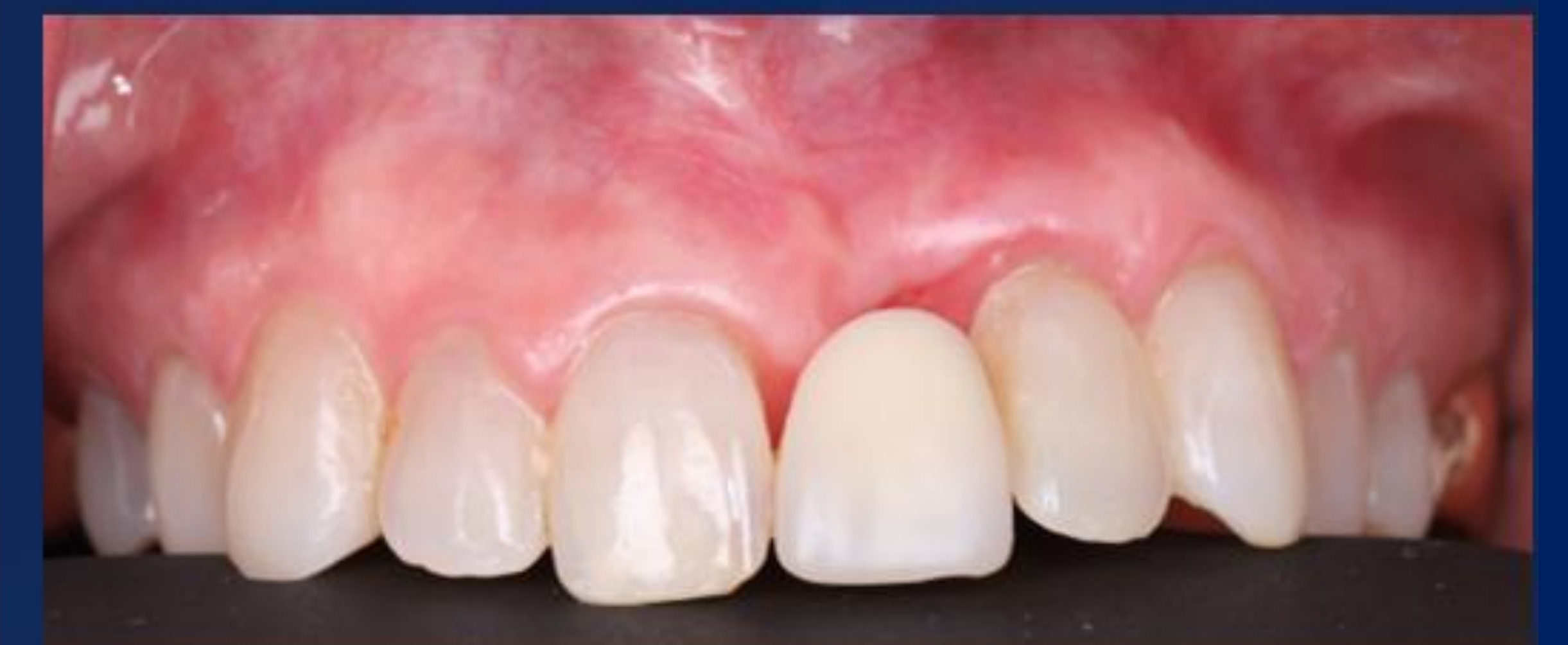

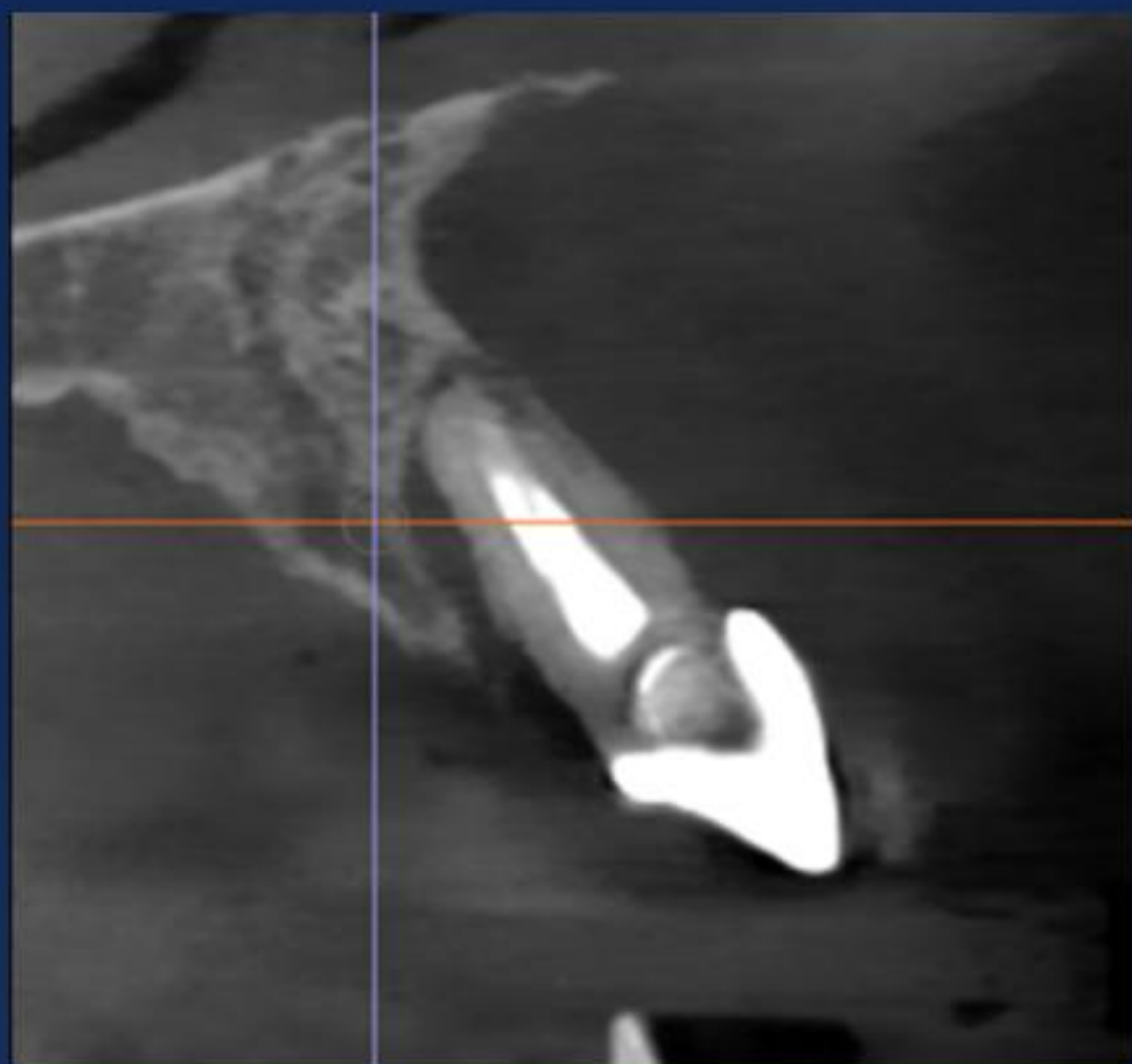

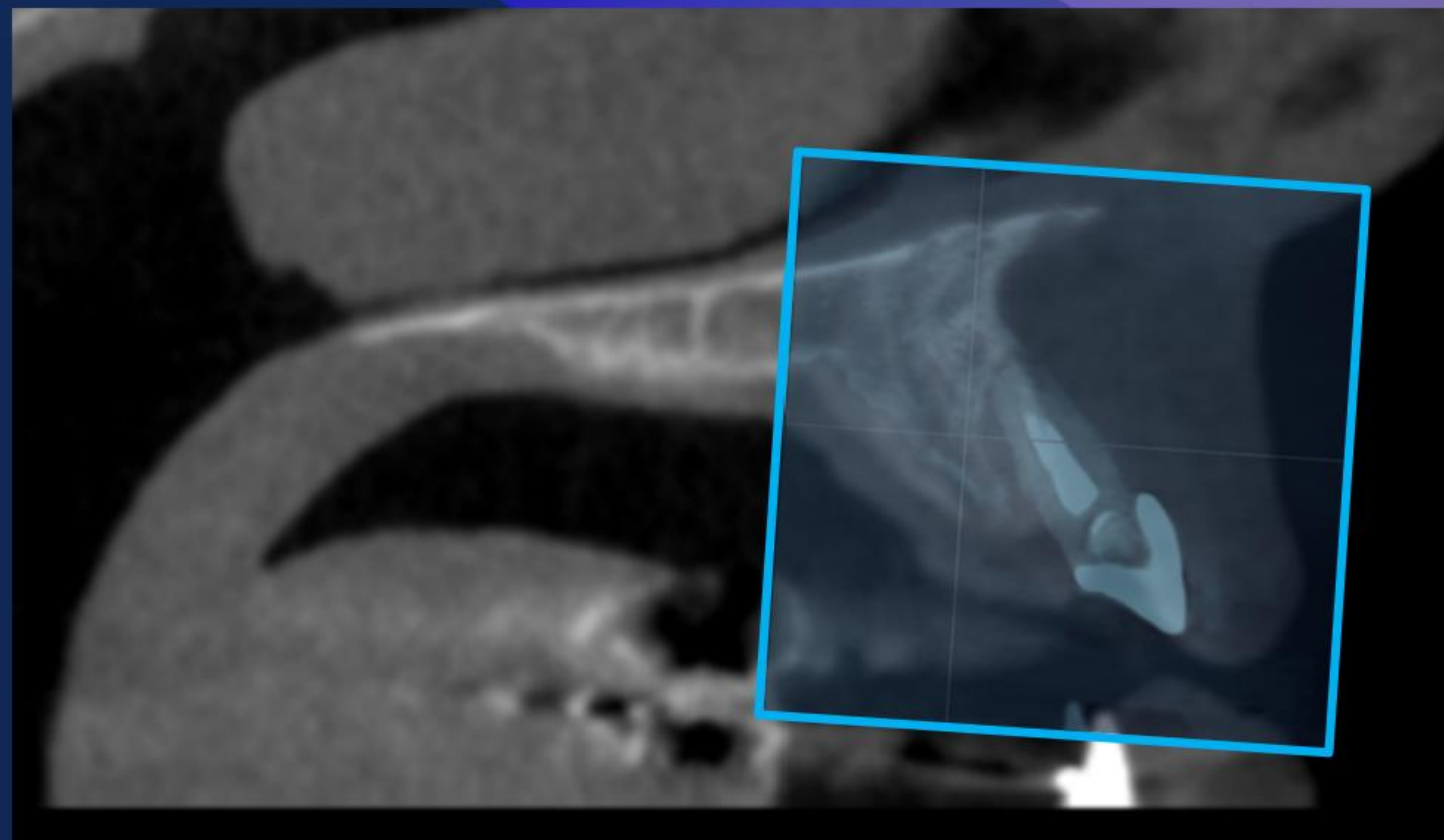

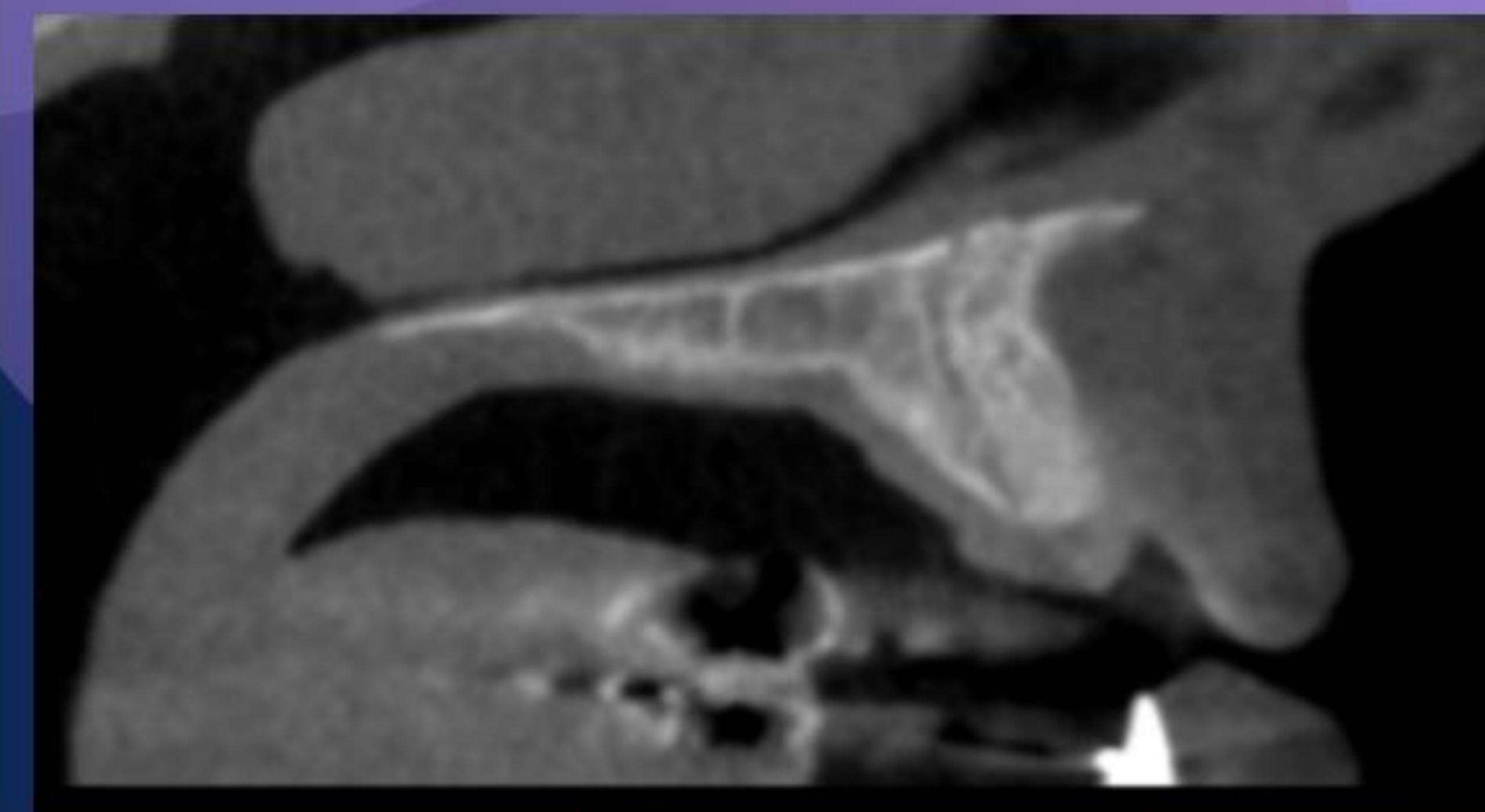

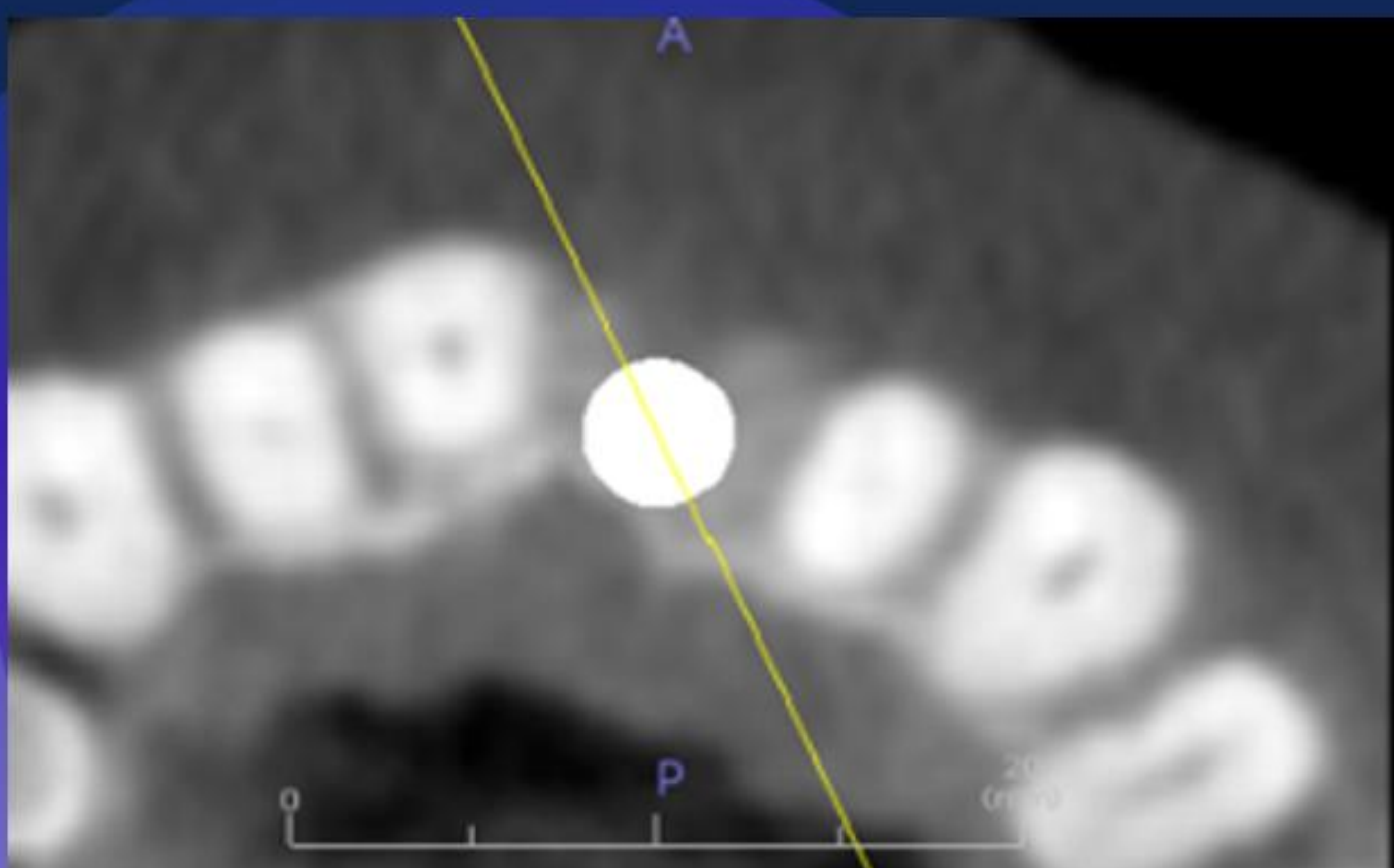

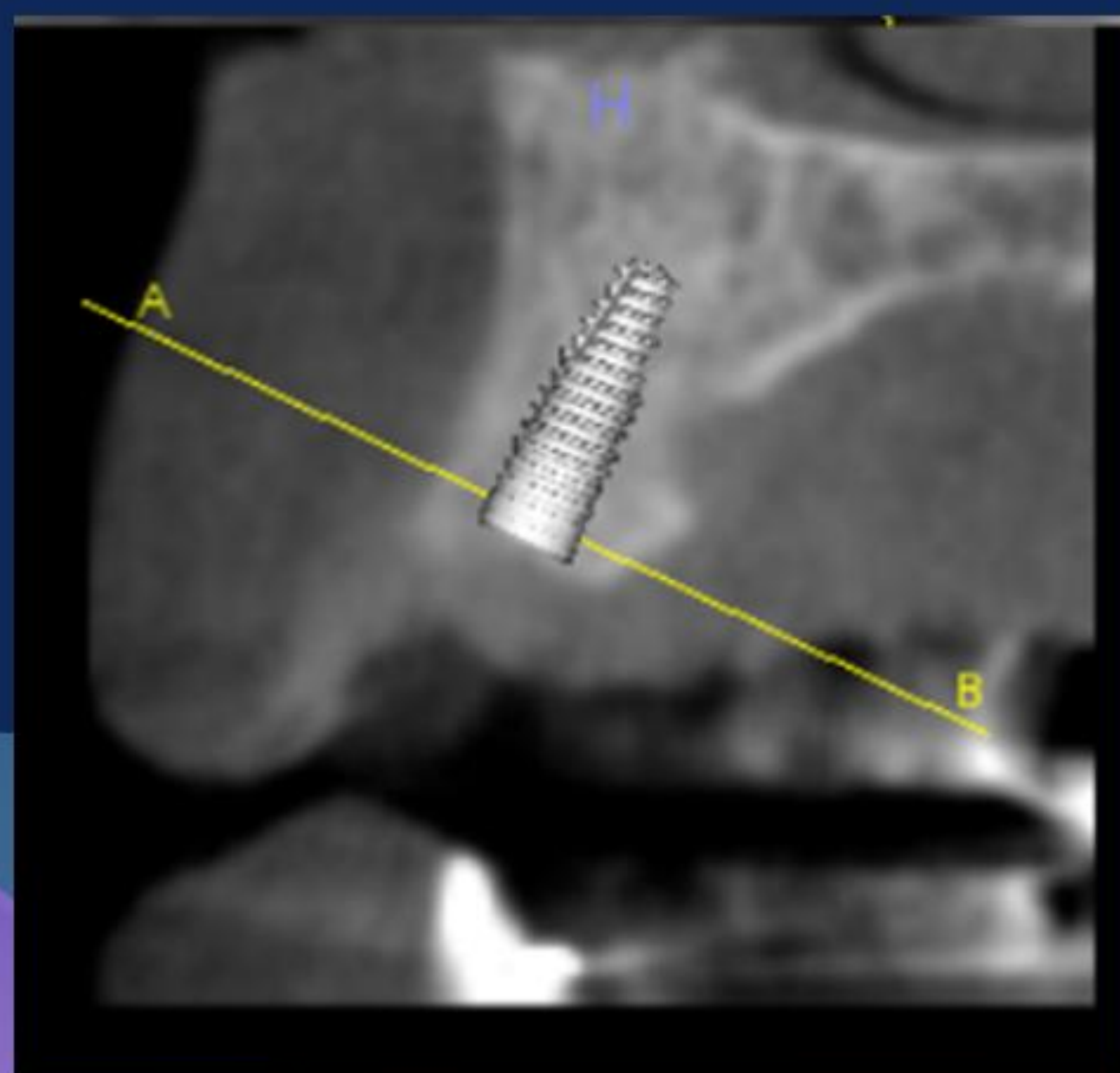

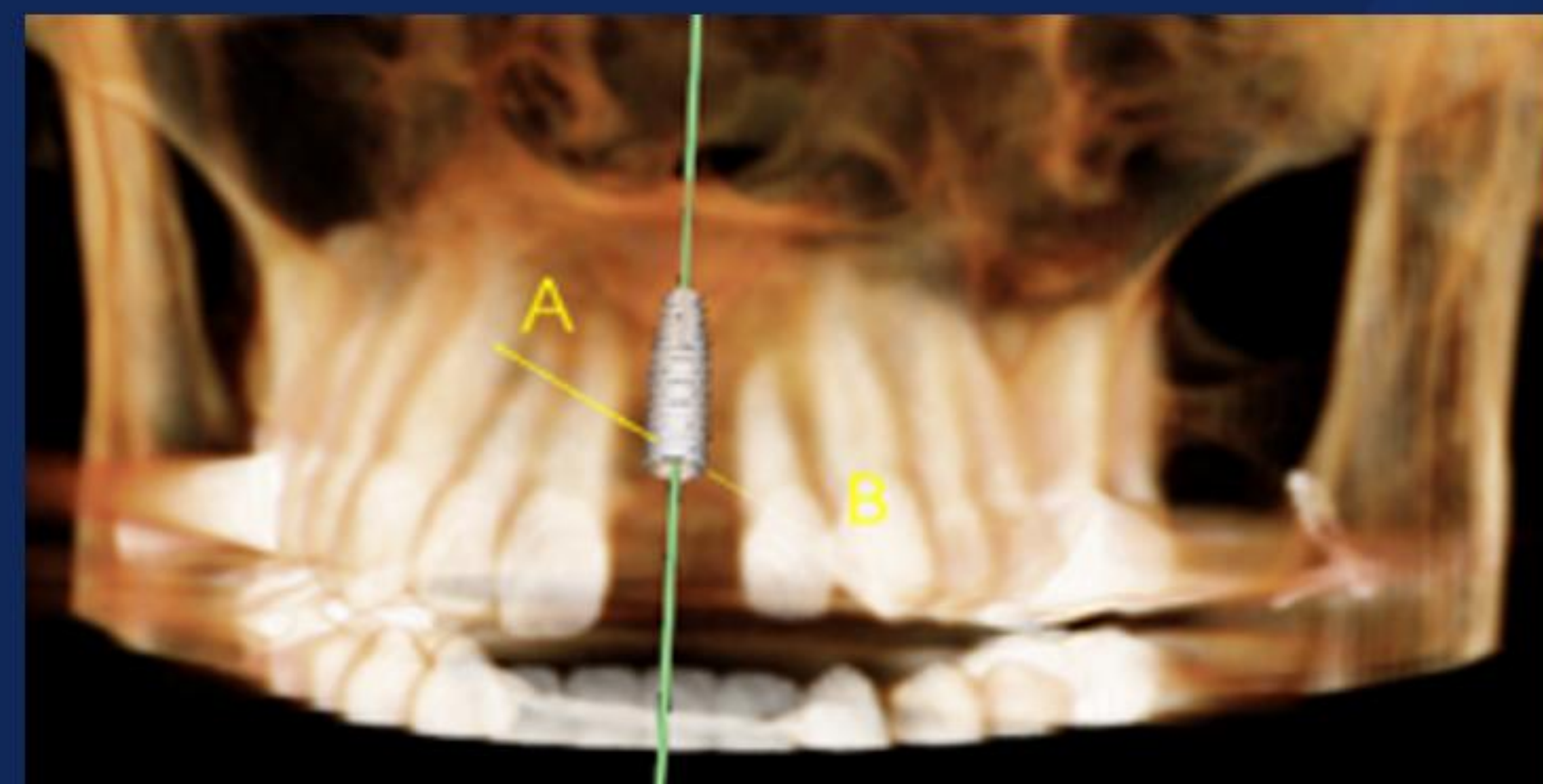

THANK YOU!

